FRANK H. NETTER, MD

ATLAS OF HUMAN ANATOMY

WITH LATIN TERMINOLOGY



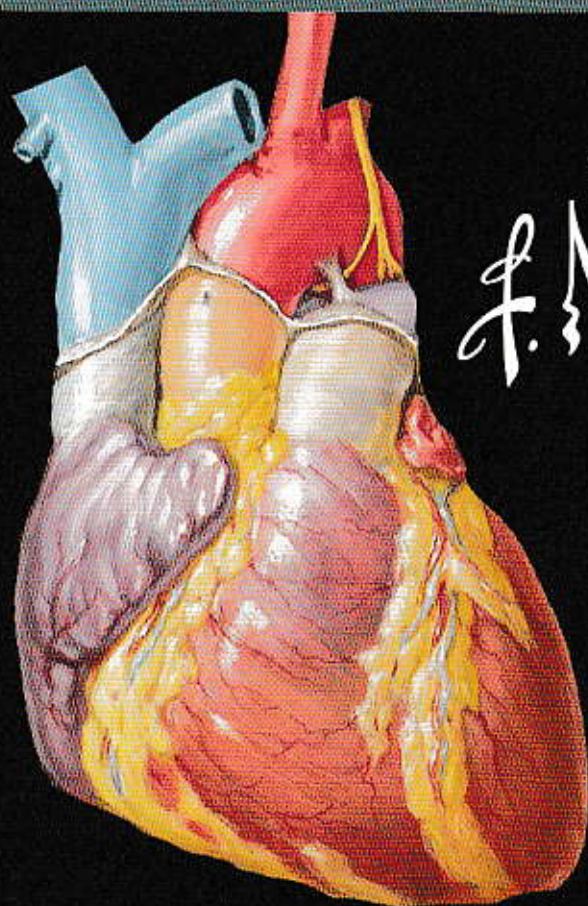

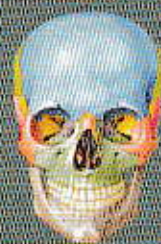

NETTER

7

SEVENTH
EDITION

ELSEVIER

CONTENTS

SECTION 1 INTRODUCTION • Plates 1-7

Introduction • Plates 1-7

- 1 Body Planes and Terms of Relationship
- 2 Surface Anatomy: Regions (Anterior View of Female)
- 3 Surface Anatomy: Regions (Posterior View of Male)
- 4 Major Arteries and Pulse Points
- 5 Major Systemic Veins of the Cardiovascular System
- 6 General Organization of the Nervous System
- 7 Overview of the Lymphatic System

Electronic Bonus Plates • Plates BP1-BP16

- BP 1 Cross Section of Skin
- BP 2 Pilosebaceous Unit
- BP 3 Major Body Cavities
- BP 4 Skeletal System: Axial and Appendicular Skeletons
- BP 5 Types of Synovial Joints
- BP 6 Joints: Connective Tissues and Articular Cartilage
- BP 7 Architecture of Bone
- BP 8 Muscular System
- BP 9 Overview of the Digestive System
- BP 10 Overview of the Endocrine System
- BP 11 Neurons and Synapses
- BP 12 Features of a Typical Peripheral Nerve
- BP 13 Sites of Visceral Referred Pain
- BP 14 General Organization of the Cardiovascular System
- BP 15 Cardiovascular System: Composition of Blood
- BP 16 Arterial Wall

SECTION 2 HEAD AND NECK • Plates 8-160

Surface Anatomy • Plate 8

- 8 Head and Neck: Surface Anatomy

Superficial Head and Neck • Plates 9-10

- 9 Cutaneous Nerves of Head and Neck
- 10 Superficial Arteries and Veins of Face and Scalp

Bones and Ligaments • Plates 11-30

- 11 Skull: Anterior View
- 12 Skull: Radiographs
- 13 Skull: Lateral View
- 14 Skull: Lateral Radiograph
- 15 Skull: Midsagittal Section
- 16 Calvaria
- 17 Cranial Base: Inferior View
- 18 Cranial Base: Superior View
- 19 Foramina and Canals of Cranial Base: Inferior View
- 20 Foramina and Canals of Cranial Base: Superior View
- 21 Skull of Newborn
- 22 Bony Framework of Head and Neck
- 23 Pterygoid Fossae
- 24 Mandible
- 25 Temporomandibular Joint
- 26 Cervical Vertebrae: Atlas and Axis
- 27 Cervical Vertebrae (continued)
- 28 Cervical Vertebrae: Uncovertebral Joints
- 29 External Craniocervical Ligaments
- 30 Internal Craniocervical Ligaments

Neck • Plates 31-41

- 31 Muscles of Facial Expression: Lateral View
- 32 Muscles of Neck: Anterior View
- 33 Fascial Layers of Neck
- 34 Cervical Fasciae
- 35 Infrahyoid and Suprahyoid Muscles
- 36 Muscles of Neck: Lateral View
- 37 Anterior and Lateral Cervical Muscles
- 38 Superficial Veins and Cutaneous Nerves of Neck
- 39 Nerves and Vessels of Neck
- 40 Nerves and Vessels of Neck (continued)
- 41 Carotid Arteries

Nasal Region • Plates 42-64

- 42 Nose
- 43 Lateral Wall of Nasal Cavity
- 44 Lateral Wall of Nasal Cavity (continued)
- 45 Medial Wall of Nasal Cavity (Nasal Septum)
- 46 Nerves of Nasal Cavity
- 47 Arteries of Nasal Cavity: Bony Nasal Septum Turned Up
- 48 Nerves of Nasal Cavity: Bony Nasal Septum Turned Up
- 49 Nose and Maxillary Sinus: Transverse Section
- 50 Paranasal Sinuses: Coronal and Transverse Sections
- 51 Paranasal Sinuses: Parasagittal Views
- 52 Paranasal Sinuses: Changes with Age

53	Salivary Glands
54	Facial Nerve Branches and Parotid Gland
55	Muscles Involved in Mastication
56	Muscles Involved in Mastication (continued)
57	Maxillary Artery
58	Proximal Maxillary and Superficial Temporal Arteries
59	Mandibular Nerve (CN V ₃)
60	Superior View of Infratemporal Fossa
61	Ophthalmic (CN V ₁) and Maxillary (CN V ₂) Nerves
62	Autonomic Innervation of Nasal Cavity
63	Nerves and Arteries of the Deep Face
64	Orientation of Nerves and Vessels of the Cranial Base

Oral Region • Plates 65-74

65	Inspection of Oral Cavity
66	Afferent Innervation of Oral Cavity and Tongue
67	Roof of Oral Cavity
68	Tongue and Salivary Glands: Sections
69	Floor of Oral Cavity
70	Tongue
71	Tongue (continued)
72	Fauces
73	Teeth
74	Teeth (continued)

Pharynx • Plates 75-86

75	Muscles of Pharynx: Partially Opened Posterior View
76	Posterior View of Pharynx: Nerves and Vessels
77	Pharynx: Medial View
78	Muscles of Pharynx: Medial View
79	Pharynx: Opened Posterior View
80	Pharyngoesophageal Junction
81	Muscles of Pharynx: Lateral View
82	Nerves of Oral, Head, and Neck Regions
83	Arteries of Oral and Pharyngeal Regions
84	Veins of Face and Neck Regions
85	Lymph Vessels and Nodes of Head and Neck
86	Lymph Vessels and Nodes of Pharynx and Tongue

Thyroid Gland and Larynx • Plates 87-93

87	Thyroid Gland: Anterior View
88	Thyroid Gland and Pharynx: Posterior View
89	Parathyroid Glands
90	Cartilages of Larynx
91	Intrinsic Muscles of Larynx
92	Nerves and Coronal Section of Larynx
93	Action of Intrinsic Muscles of Larynx

BP25	Afferent Innervation of Oral Cavity and Pharynx
BP26	Fasciae of Orbit and Eyeball
BP27	Tympanic Cavity
BP28	Anatomy of the Pediatric Ear
BP29	Auditory Tube (Eustachian)
BP30	Arteries and Veins of Hypothalamus and Hypophysis
BP31	Cranial Imaging (MRV and MRA)
BP32	Axial and Coronal MRIs of Brain

SECTION 3 BACK AND SPINAL CORD • Plates 161-186

Surface Anatomy • Plate 161

161	Back: Surface Anatomy
-----	-----------------------

Bones and Ligaments • Plates 162-168

162	Vertebral Column
163	Thoracic Vertebrae
164	Lumbar Vertebrae
165	Vertebrae: Radiograph and MRI
166	Sacrum and Coccyx
167	Vertebral Ligaments: Lumbosacral Region
168	Vertebral Ligaments: Lumbar Region

Spinal Cord • Plates 169-179

169	Spinal Cord and Anterior Rami
170	Relation of Spinal Nerve Roots to Vertebrae
171	Dermatomes
172	Sympathetic Nervous System: Schema
173	Parasympathetic Nervous System: Schema
174	Spinal Meninges and Nerve Roots
175	Spinal Nerve Origin: Cross Sections
176	Arteries of Spinal Cord: Schema
177	Arteries of Spinal Cord: Intrinsic Distribution
178	Veins of Spinal Cord and Vertebral Column
179	Veins of Vertebral Column: Vertebral Veins

Muscles and Nerves • Plates 180-184

180	Muscles of Back: Superficial Layer
181	Muscles of Back: Intermediate Layer
182	Muscles of Back: Deep Layer
183	Nerves of Back
184	Suboccipital Triangle

Cross-Sectional Anatomy • Plates 185-186

- | | |
|-----|--|
| 185 | Lumbar Region of Back: Cross Section |
| 186 | Typical Thoracic Spinal Nerve: Cross Section |

Structures with High Clinical Significance • Table 3.1

Muscle Tables • Tables 3.2-3.4

Electronic Bonus Plates • Plates BP33-BP43

- | | |
|------|---|
| BP33 | Vertebral Ligaments |
| BP34 | Cervical Spine: Radiographs |
| BP35 | Cervical Spine: MRI and Radiograph |
| BP36 | Thoracolumbar Spine: Lateral Radiograph |
| BP37 | Lumbar Vertebrae: Radiographs |
| BP38 | Lumbar Spine: MRIs |
| BP39 | Sympathetic Nervous System: General Topography |
| BP40 | Parasympathetic Nervous System: General Topography |
| BP41 | Cholinergic and Adrenergic Synapses: Schema |
| BP42 | Vertebral Veins: Detail Showing Venous Communications |
| BP43 | Spinal Cord Cross Sections: Fiber Tracts |

SECTION 4 THORAX • Plates 187-248

Surface Anatomy • Plate 187

- | | |
|-----|-------------------------|
| 187 | Thorax: Surface Anatomy |
|-----|-------------------------|

Mammary Gland • Plates 188-191

- | | |
|-------|--|
| 188 * | Mammary Gland |
| 189 | Arteries of Mammary Gland |
| 190 | Lymph Vessels and Nodes of Mammary Gland |
| 191 | Lymphatic Drainage of Breast |

Body Wall • Plates 192-201

- | | |
|-----|---------------------------------------|
| 192 | Bony Framework of Thorax |
| 193 | Ribs and Associated Joints |
| 194 | Anterior Thoracic Wall |
| 195 | Anterior Thoracic Wall (continued) |
| 196 | Anterior Thoracic Wall: Internal View |
| 197 | Intercostal Nerves and Arteries |
| 198 | Veins of Internal Thoracic Wall |
| 199 | Phrenic Nerve |
| 200 | Diaphragm: Thoracic Surface |
| 201 | Diaphragm: Abdominal Surface |

Lungs • Plates 202-214

202	Topography of Lungs: Anterior View
203	Topography of Lungs: Posterior View
204	Lungs in Situ: Anterior View
205	Lungs: Medial Views
206	Bronchopulmonary Segments
207	Bronchopulmonary Segments (continued)
208	Trachea and Major Bronchi
209	Bronchi and Intrapulmonary Airways
210	Great Vessels of Superior Mediastinum
211	Bronchial Arteries and Veins
212	Lymph Vessels and Nodes of Lung
213	Autonomic Nerves of Thorax
214	Innervation of Tracheobronchial Tree: Schema

Heart • Plates 215-233

215	Heart in Situ
216	Heart: Anterior Exposure
217	Heart: Radiographs and CT Angiogram; Auscultation of Heart
218	Heart: Base and Diaphragmatic Surface
219	Pericardial Sac
220	Mediastinum: Cross Section
221	Thorax: Coronal Section of Heart and Ascending Aorta
222	Coronary Arteries and Cardiac Veins
223	Coronary Arteries: Imaging
224	Right Atrium and Ventricle
225	Left Atrium and Ventricle
226	Valves and Fibrous Skeleton of Heart
227	Valves and Fibrous Skeleton of Heart (continued)
228	Atria, Ventricles, and Interventricular Septum
229	Conducting System of Heart
230	Nerves of Thorax
231	Innervation of Heart: Schema
232	Innervation of Blood Vessels: Schema
233	Prenatal and Postnatal Circulation

Mediastinum • Plates 234-243

234	Mediastinum: Right Lateral View
235	Mediastinum: Left Lateral View
236	Esophagus in Situ
237	Topography and Constrictions of Esophagus
238	Musculature of Esophagus
239	Esophagogastric Junction
240	Arteries of Esophagus
241	Veins of Esophagus
242	Lymph Vessels and Nodes of Esophagus
243	Nerves of Esophagus

Regional Scans • Plate 244

244 Chest Scans: Axial CT Images

Cross-Sectional Anatomy • Plates 245-248

- 245 Cross Section of Thorax at T3 Level
- 246 Cross Section of Thorax at T3-4 Disc Level
- 247 Cross Section of Thorax at T4-5 Disc Level
- 248 Cross Section of Thorax at T7 Level

Structures with High Clinical Significance • Tables 4.1-4.2

Muscle Table • Table 4.3

Electronic Bonus Plates • Plates BP44-BP57

- BP44 Respiratory System
- BP45 Cervical Ribs and Related Anomalies
- BP46 Muscle Attachments of Ribs
- BP47 Muscles of Respiration
- BP48 Intrapulmonary Airways: Schema
- BP49 Intrapulmonary Blood Circulation: Schema
- BP50 Gas Exchange
- BP51 Anterior Aspect of Heart
- BP52 Coronary Arteries: Right Anterior Oblique Views with Arteriograms
- BP53 Coronary Arteries and Cardiac Veins: Variations
- BP54 Intrinsic Nerves and Variations in Nerves of Esophagus
- BP55 Arteries of Esophagus: Variations
- BP56 Thorax: Coronal Section (Midaxillary Line, Tracheal Bifurcation, Left Atrium)
- BP57 Thorax: Coronal CTs

SECTION 5 ABDOMEN • Plates 249-332

Surface Anatomy • Plate 249

249 Abdomen: Surface Anatomy

Body Wall • Plates 250-269

- 250 Bony Framework of Abdomen
- 251 Regions and Planes of Abdomen
- 252 Anterior Abdominal Wall: Superficial Dissection
- 253 Anterior Abdominal Wall: Intermediate Dissection
- 254 Anterior Abdominal Wall: Deep Dissection
- 255 Rectus Sheath: Cross Section
- 256 Anterior Abdominal Wall: Internal View

257	Posterolateral Abdominal Wall
258	Arteries of Anterior Abdominal Wall
259	Veins of Anterior Abdominal Wall
260	Nerves of Anterior Abdominal Wall
261	Thoracoabdominal Nerves
262	Inguinal Region: Dissections
263	Inguinal Canal and Spermatic Cord
264	Femoral Sheath and Inguinal Canal
265	Posterior Abdominal Wall: Internal View
266	Arteries of Posterior Abdominal Wall
267	Veins of Posterior Abdominal Wall
268	Lymph Vessels and Nodes of Posterior Abdominal Wall
269	Nerves of Posterior Abdominal Wall

Peritoneal Cavity • Plates 270-275

270	Greater Omentum and Abdominal Viscera
271	Mesenteric Relations of Intestines
272	Mesenteric Relations of Intestines (continued)
273	Omental Bursa: Stomach Reflected
274	Omental Bursa: Cross Section
275	Peritoneum of Posterior Abdominal Wall

Viscera (Gut) • Plates 276-283

276	Stomach in Situ
277	Mucosa of Stomach
278	Duodenum in Situ
279	Mucosa and Musculature of Small Intestine
280	Ileocecal Region
281	Ileocecal Region (continued)
282	Vermiform Appendix
283	Mucosa and Musculature of Large Intestine

Viscera (Accessory Organs) • Plates 284-289

284	Surfaces and Bed of Liver
285	Liver in Situ: Vascular and Duct Systems
286	Liver Structure: Schema
287	Gall Bladder, Extrahepatic Bile Ducts, and Pancreatic Duct
288	Pancreas in Situ
289	Spleen

Visceral Vasculature • Plates 290-300

290	Arteries of Stomach, Liver, and Spleen
291	Arteries of Liver, Pancreas, Duodenum, and Spleen
292	Celiac Arteriogram and CT Angiogram
293	Arteries of Duodenum and Head of Pancreas
294	Arteries of Small Intestine
295	Arteries of Large Intestine

296	Veins of Stomach, Duodenum, Pancreas, and Spleen
297	Veins of Small Intestine
298	Veins of Large Intestine
299	Hepatic Portal Vein Tributaries: Portacaval Anastomoses
300	Autonomic Nerves and Ganglia

Innervation • Plates 301-310

301	Autonomic Innervation of Stomach and Duodenum
302	Autonomic Innervation of Stomach and Duodenum (continued)
303	Autonomic Innervation of Esophagus, Stomach, and Duodenum: Schema
304	Autonomic Innervation of Small Intestine
305	Autonomic Innervation of Large Intestine
306	Autonomic Innervation of Intestines: Schema
307	Autonomic Reflex Pathways: Schema
308	Enteric Plexuses of Intestine
309	Autonomic Innervation of Liver: Schema
310	Autonomic Innervation of Pancreas: Schema

Kidneys and Suprarenal Glands • Plates 311-324

311	Kidneys in Situ: Anterior Views
312	Kidneys in Situ: Posterior Views
313	Renal Artery and Vein in Situ
314	Gross Structure of Kidney
315	Intrarenal Arteries and Renal Segments
316	Ureters in Abdomen and Pelvis
317	Arteries of Ureters and Urinary Bladder
318	Renal Fasciae
319	Lymph Vessels and Nodes of Kidneys and Urinary Bladder
320	Autonomic Nerves of Kidneys, Ureters, and Urinary Bladder
321	Autonomic Innervation of Kidneys and Upper Ureters: Schema
322	Autonomic Nerves of Suprarenal Glands: Dissection and Schema
323	Arteries and Veins of Suprarenal Glands in Situ
324	Abdominal Wall and Viscera: Paramedian (Parasagittal) Section

Lymphatics • Plate 325

325	Abdominal and Pelvic Lymphatics: Schema
-----	---

Regional Scans • Plates 326-327

326	Abdominal Scans: Axial CT Images
327	Abdominal Scans: Axial CT Images (continued)

Cross-Sectional Anatomy • Plates 328-332

328	Cross Section at T10, Esophagogastric Junction
329	Cross Section at T12, Inferior to Xiphoid Process
330	Cross Section at T12–L1, Intervertebral Disc
331	Cross Section at L1–2, Intervertebral Disc
332	Cross Section at L3–4

Structures with High Clinical Significance • Tables 5.1-5.2

Muscle Table • Table 5.3

Electronic Bonus Plates • Plates BP58-BP87

BP58	Inguinal and Femoral Regions
BP59	Indirect Inguinal Hernia
BP60	Variations in Position and Contour of Stomach in Relation to Body Habitus
BP61	Layers of Duodenal Wall
BP62	CT and MRCP Showing Appendix, Gallbladder, and Ducts; Nerve Branches of Hepatic Artery
BP63	Topography of Liver
BP64	Variations in Form of Liver
BP65	Sigmoid Colon: Variations in Position
BP66	Variations in Arterial Supply to Cecum and Posterior Peritoneal Attachment of Cecum
BP67	Variations in Pancreatic Duct
BP68	Variations in Cystic, Hepatic, and Pancreatic Ducts
BP69	Variations in Cystic Artery
BP70	Variations in Hepatic Artery
BP71	Variations and Anomalies of Hepatic Portal Vein
BP72	Variations in Celiac Trunk
BP73	Variations in Colic Artery
BP74	Variations in Colic Artery (continued)
BP75	Variations in Renal Artery and Vein
BP76	Histology of Renal Corpuscle
BP77	Nephron and Collecting Tubule: Schema
BP78	Blood Vessels in Parenchyma of Kidney: Schema
BP79	Lymph Vessels and Nodes of Stomach
BP80	Lymph Vessels and Nodes of Pancreas
BP81	Lymph Vessels and Nodes of Small Intestine
BP82	Lymph Vessels and Nodes of Large Intestine
BP83	Lymph Vessels and Nodes of Liver
BP84	Schematic Cross Section of Abdomen at Middle T12
BP85	Transverse Section of Abdomen: Level of L5, Near Transtubercular Plane
BP86	Transverse Section of Abdomen: Level of S1, Anterior Superior Iliac Spine
BP87	Axial CT Image of Upper Abdomen

SECTION 6 PELVIS AND PERINEUM • Plates 333-401

Surface Anatomy • Plate 333

- 333 Pelvis and Perineum: Surface Anatomy

Bones and Ligaments • Plates 334-338

- 334 Bony Framework of Pelvis
- 335 Male and Female Pelvis: Radiographs
- 336 Sex Differences of Pelvis: Measurements
- 337 Bones and Ligaments of Pelvis
- 338 Bones and Ligaments of Pelvis (continued)

Pelvic Floor and Contents • Plates 339-349

- 339 Pelvic Diaphragm: Female
- 340 Pelvic Diaphragm: Female (continued)
- 341 Pelvic Diaphragm: Female (continued)
- 342 Pelvic Diaphragm: Male
- 343 Pelvic Diaphragm: Male (continued)
- 344 Pelvic Contents: Female
- 345 Pelvic Viscera and Perineum: Female
- 346 Pelvic Viscera: Female
- 347 Endopelvic Fascia and Potential Spaces
- 348 Pelvic Contents: Male
- 349 Pelvic Viscera and Perineum: Male

Urinary Bladder • Plates 350-352

- 350 Urinary Bladder: Orientation and Supports
- 351 Female Sphincters
- 352 Urinary Bladder: Female and Male

Uterus, Vagina, and Supporting Structures • Plates 353-357

- 353 Uterus, Vagina, and Supporting Structures
- 354 Uterus: Fascial Ligaments
- 355 Uterus and Adnexa
- 356 Female Pelvic Relationships
- 357 Pelvic Ligaments

Perineum and External Genitalia: Female • Plates 358-361

- 358 Female Perineum and External Genitalia (Vulva)
- 359 Female Perineum (Superficial Dissection)
- 360 Female Perineum and Deep Perineum
- 361 Female Perineal Spaces

Perineum and External Genitalia: Male • Plates 362-369

362	Male Perineum and External Genitalia (Superficial Dissection)
363	Male Perineum and External Genitalia (Deeper Dissection)
364	Penis
365	Male Perineal Spaces
366	Prostate and Seminal Gland
367	Urethra
368	Descent of Testis
369	Scrotum and Contents

Homologues of Genitalia • Plates 370-371

370	Homologues of External Genitalia
371	Homologues of Internal Genitalia

Testis, Epididymis, and Ductus Deferens • Plate 372

372	Testis, Epididymis, and Ductus Deferens
-----	---

Rectum • Plates 373-378

373	Rectum in Situ: Female and Male
374	Ischioanal Fossae
375	Rectum and Anal Canal
376	Anorectal Musculature
377	External Anal Sphincter: Perineal Views
378	Actual and Potential Perineopelvic Spaces

Regional Scan • Plate 379

379	Pelvic Scans: Sagittal T2-Weighted MRIs
-----	---

Vasculature • Plates 380-390

380	Arteries of Rectum and Anal Canal: Male Posterior View
381	Veins of Rectum and Anal Canal: Female Anterior View
382	Arteries and Veins of Pelvic Organs: Female Anterior View
383	Arteries and Veins of Testis: Anterior View
384	Arteries of Pelvis: Female
385	Arteries and Veins of Pelvis: Male
386	Arteries and Veins of Perineum and Uterus
387	Arteries and Veins of Perineum: Male
388	Lymph Vessels and Nodes of Pelvis and Genitalia: Female
389	Lymph Vessels and Nodes of Perineum: Female
390	Lymph Vessels and Nodes of Pelvis and Genitalia: Male

Innervation • Plates 391-399

- 391 Nerves of External Genitalia: Male
- 392 Nerves of Pelvic Viscera: Male
- 393 Nerves of Perineum: Male
- 394 Nerves of Pelvic Viscera: Female
- 395 Nerves of Perineum and External Genitalia: Female
- 396 Neuropathways in Parturition
- 397 Innervation of Female Reproductive Organs: Schema
- 398 Innervation of Male Reproductive Organs: Schema
- 399 Innervation of Urinary Bladder and Lower Ureter: Schema

Cross-Sectional Anatomy • Plates 400-401

- 400 Male Pelvis: Cross Section of Bladder-Prostate Junction
- 401 Female Pelvis: Cross Section of Vagina and Urethra

Structures with High Clinical Significance • Tables 6.1-6.2

Muscle Tables • Tables 6.3-6.4

Electronic Bonus Plates • Plates BP88-BP98

- BP88 Fasciae of Male and Female Pelvis and Perineum
- BP89 Male and Female Cystourethrograms
- BP90 Female Urethra
- BP91 Genetics of Reproduction
- BP92 Menstrual Cycle
- BP93 Testes
- BP94 Uterine Development
- BP95 Ovary, Oocytes, and Follicles
- BP96 Variations in Hymen
- BP97 Cross Section Through Prostate
- BP98 Arteries and Veins of Pelvis: Male

SECTION 7 UPPER LIMB • Plates 402-470

Surface Anatomy • Plate 402

- 402 Upper Limb: Surface Anatomy

Cutaneous Anatomy • Plates 403-407

- 403 Dermatomes of Upper Limb and Segmental Nerve Function
- 404 Cutaneous Innervation of Upper Limb
- 405 Cutaneous Nerves and Superficial Veins of Proximal Upper Limb
- 406 Cutaneous Nerves and Superficial Veins of Forearm and Hand
- 407 Lymph Vessels and Nodes of Upper Limb

Shoulder and Axilla • Plates 408-420

- 408 Clavicle and Sternoclavicular Joint
- 409 Humerus and Scapula: Anterior Views
- 410 Humerus and Scapula: Posterior Views
- 411 Shoulder: Anteroposterior Radiograph
- 412 Shoulder with Details of Glenohumeral Joint
- 413 Muscles of Shoulder
- 414 Axilla: Posterior Wall
- 415 Muscles of Rotator (Compressor) Cuff
- 416 Pectoral, Clavipectoral, and Axillary Fasciae
- 417 Scapulothoracic and Shoulder Dissection
- 418 Axillary Artery and Anastomoses Around Scapula
- 419 Axilla: Anterior View
- 420 Brachial Plexus: Schema

Arm • Plates 421-425

- 421 Muscles of Arm: Anterior Views
- 422 Muscles of Arm: Posterior Views
- 423 Brachial Artery in Situ
- 424 Arteries of Arm and Proximal Forearm
- 425 Arm: Serial Cross Sections

Elbow and Forearm • Plates 426-441

- 426 Bones of Elbow
- 427 Elbow: Radiographs
- 428 Ligaments of Elbow
- 429 Bones of Forearm
- 430 Individual Muscles of Forearm: Rotators of Radius
- 431 Individual Muscles of Forearm: Extensors of Wrist and Digits
- 432 Individual Muscles of Forearm: Flexors of Wrist
- 433 Individual Muscles of Forearm: Flexors of Digits
- 434 Muscles of Forearm (Superficial Layer): Posterior View
- 435 Muscles of Forearm (Deeper Layer): Posterior View
- 436 Muscles of Forearm (Superficial Layer): Anterior View
- 437 Muscles of Forearm (Intermediate Layer): Anterior View
- 438 Muscles of Forearm (Deep Layer): Anterior View
- 439 Attachments of Muscles of Forearm: Anterior View
- 440 Attachments of Muscles of Forearm: Posterior View
- 441 Forearm: Serial Cross Sections, Anterior View

Wrist and Hand • Plates 442-461

- 442 Carpal Bones
- 443 Movements of Wrist
- 444 Ligaments of Wrist
- 445 Ligaments of Wrist (continued)
- 446 Bones of Wrist and Hand
- 447 Wrist and Hand: Radiographs

448	Metacarpophalangeal and Interphalangeal Ligaments
449	Wrist and Hand: Superficial Palmar Dissections
450	Wrist and Hand: Deeper Palmar Dissections
451	Lumbrical Muscles and Bursae, Spaces, and Sheaths: Schema
452	Flexor Tendons, Arteries, and Nerves at Wrist
453	Bursae, Spaces, and Tendon Sheaths of Hand
454	Flexor and Extensor Tendons in Fingers
455	Intrinsic Muscles of Hand
456	Arteries and Nerves of Hand: Palmar Views
457	Wrist and Hand: Superficial Dissection
458	Wrist and Hand: Superficial Dorsal Dissection
459	Nerves and Arteries of Dorsal Hand and Wrist
460	Extensor Tendons at Wrist
461	Fingers

Neurovasculature • Plates 462-469

462	Cutaneous Innervation of Wrist and Hand
463	Arteries and Nerves of Upper Limb: Anterior View
464	Nerves of Upper Limb
465	Musculocutaneous Nerve: Anterior View
466	Median Nerve
467	Ulnar Nerve
468	Radial Nerve in Arm and Nerves of Posterior Shoulder: Posterior View
469	Radial Nerve in Forearm and Hand

Regional Imaging • Plate 470

470	Shoulder MRI and CT Scan
-----	--------------------------

Structures with High Clinical Significance • Tables 7.1-7.2

Muscle Tables • Tables 7.3-7.6

Electronic Bonus Plates • Plates BP99-BP106

BP99	Veins of Upper Limb
BP100	Arteries of Arm and Proximal Forearm
BP101	Arteries of Forearm and Hand
BP102	Ligaments of Wrist
BP103	Flexor and Extensor Zones of Hand
BP104	Section Through Metacarpal and Distal Carpal Bones
BP105	Cross Section of Hand: Axial View
BP106	Cross Section of Hand: Axial View (continued)

SECTION 8 LOWER LIMB • Plates 471-535

Surface Anatomy • Plate 471

- 471 Lower Limb: Surface Anatomy

Cutaneous Anatomy • Plates 472-475

- 472 Dermatomes of Lower Limb and Segmental Nerve Function
- 473 Superficial Nerves and Veins of Lower Limb: Anterior View
- 474 Superficial Nerves and Veins of Lower Limb: Posterior View
- 475 Lymph Vessels and Nodes of Lower Limb

Hip and Thigh • Plates 476-496

- 476 Coxal Bone
- 477 Hip Joint
- 478 Hip Joint: Anteroposterior Radiograph
- 479 Femur
- 480 Bony Attachments of Muscles of Hip and Thigh: Anterior View
- 481 Bony Attachments of Muscles of Hip and Thigh: Posterior View
- 482 Muscles of Thigh: Anterior Views
- 483 Muscles of Thigh: Anterior Views (continued)
- 484 Muscles of Hip and Thigh: Lateral View
- 485 Muscles of Hip and Thigh: Posterior Views
- 486 Psoas and Iliacus Muscles
- 487 Lumbosacral and Coccygeal Plexuses
- 488 Lumbar Plexus
- 489 Sacral and Coccygeal Plexuses
- 490 Arteries and Nerves of Thigh: Anterior Views
- 491 Arteries and Nerves of Thigh: Anterior Views (continued)
- 492 Arteries and Nerves of Thigh: Posterior View
- 493 Nerves of Hip and Buttock
- 494 Hip Bursae: Posterior and Anterolateral Views
- 495 Arteries of Femoral Head and Neck
- 496 Thigh: Serial Cross Sections

Knee • Plates 497-503

- 497 Knee: Medial and Lateral Views
- 498 Knee: Anterior Views
- 499 Knee: Interior Views
- 500 Knee: Cruciate and Collateral Ligaments
- 501 Knee: Anteroposterior Radiograph and Posterior View
- 502 Knee: Posterior and Sagittal Views
- 503 Arteries of Lower Limb: Schema

Leg • Plates 504-514

504	Tibia and Fibula
505	Tibia and Fibula (continued)
506	Attachments of Muscles of Leg
507	Muscles of Leg (Superficial Dissection): Posterior View
508	Muscles of Leg (Intermediate Dissection): Posterior View
509	Muscles of Leg (Deep Dissection): Posterior View
510	Muscles of Leg: Lateral View
511	Muscles of Leg (Superficial Dissection): Anterior View
512	Muscles of Leg (Deep Dissection): Anterior View
513	Venous Drainage of Leg
514	Leg: Cross Sections and Fascial Compartments

Ankle and Foot • Plates 515-528

515	Bones of Foot
516	Bones of Foot (continued)
517	Calcaneus
518	Ligaments and Tendons of Ankle
519	Ligaments and Tendons of Foot: Plantar View
520	Tendon Sheaths of Ankle
521	Muscles of Dorsum of Foot: Superficial Dissection
522	Dorsum of Foot: Deep Dissection
523	Plantar Region of Foot: Superficial Dissection
524	Muscles of Plantar Region of Foot: First Layer
525	Muscles of Plantar Region of Foot: Second Layer
526	Muscles of Plantar Region of Foot: Third Layer
527	Interosseous Muscles and Deep Arteries of Foot
528	Interosseous Muscles of Foot

Neurovasculature • Plates 529-533

529	Femoral Nerve and Lateral Femoral Cutaneous Nerve
530	Obturator Nerve
531	Sciatic Nerve and Posterior Femoral Cutaneous Nerve
532	Tibial Nerve
533	Common Fibular Nerve

Regional Imaging • Plates 534-535

534	Hip MRI and 3D CT
535	Ankle: Radiographs

Structures with High Clinical Significance • Tables 8.1-8.2

Muscle Tables • Tables 8.3-8.6

Electronic Bonus Plates • Plates BP107-BP117

- BP107 Veins of Lower Limb
- BP108 Arteries of Thigh and Knee
- BP109 Cross-Sectional Anatomy of Hip: Axial View
- BP110 Arteries of Knee and Foot
- BP111 Leg: Serial Cross Sections
- BP112 Osteology of Knee
- BP113 Knee Radiograph: Lateral View
- BP114 Anatomy of Foot: Nerves and Arteries
- BP115 Cross-Sectional Anatomy of Ankle and Foot
- BP116 Cross-Sectional Anatomy of Ankle and Foot (continued)
- BP117 Anatomy of Toenail